

Umbilical cord



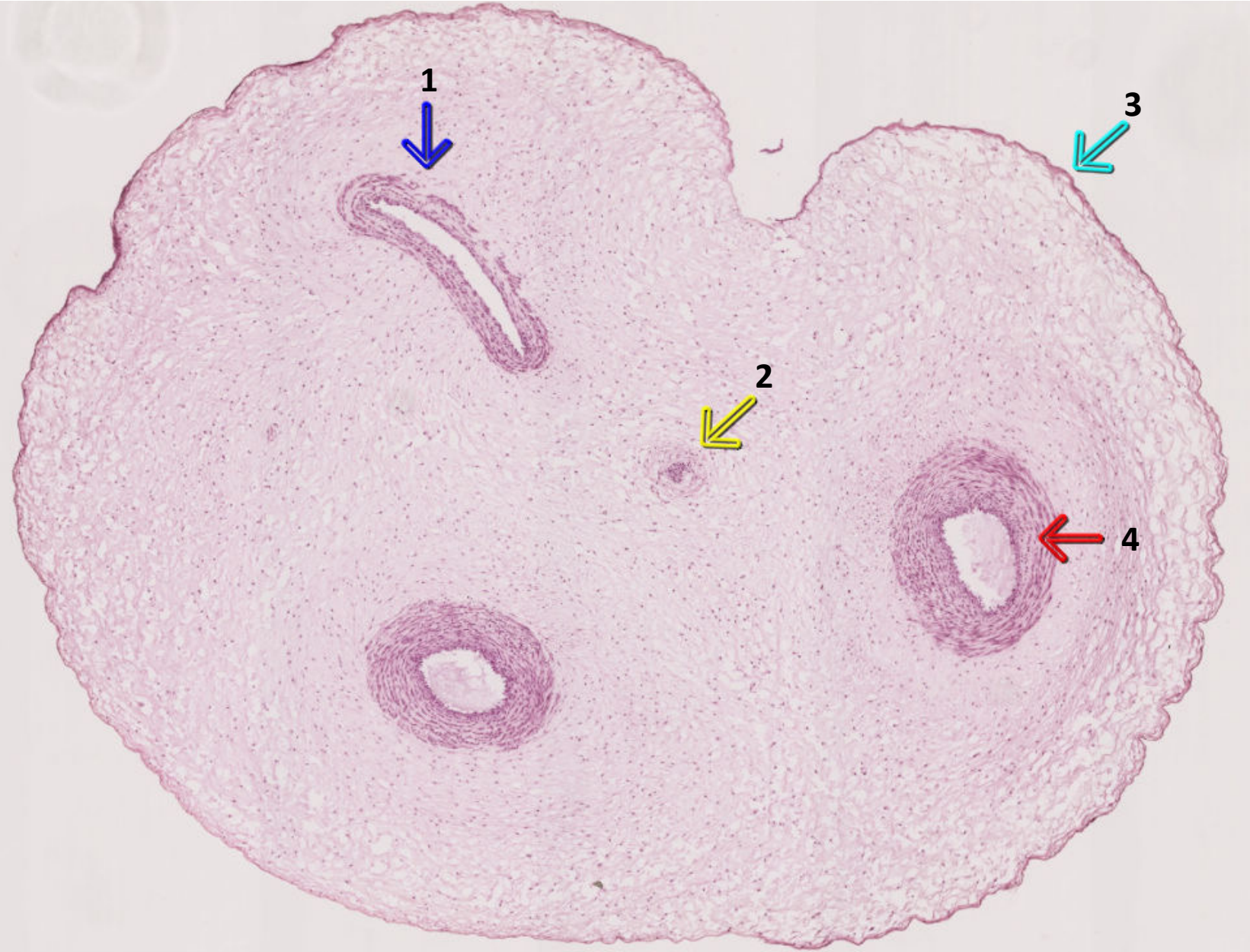

*1 – umbilical vein

*2 – allantoic duct

*3 – amnion

*4 – umbilical artery

1 mm